Avulsion injury images:



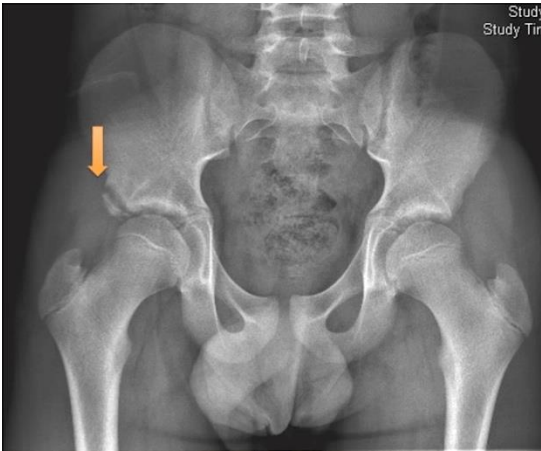

Anteroposterior x-ray of a right hip anterior inferior iliac spine avulsion in a 12 year old hockey player

https://www.researchgate.net/figure/Anteroposterior-radiograph-of-a-right-hip-anterior-inferior-iliac-spine-avulsion-arrow_fig1_310659487



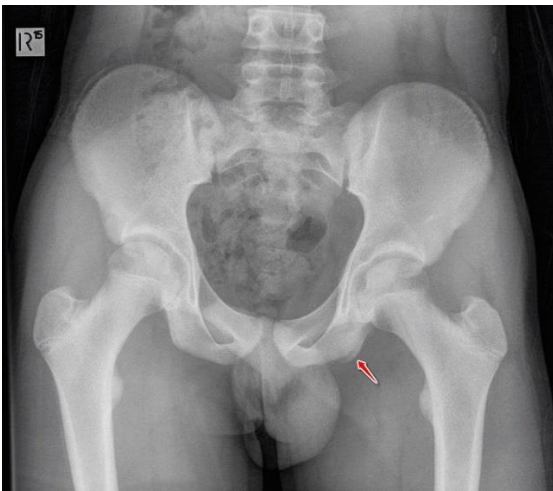

Left ischial tuberosity inferior avulsion injury in a 14 year old male soccer player

<https://radiopaedia.org/cases/ischial-tuberosity-avulsion>



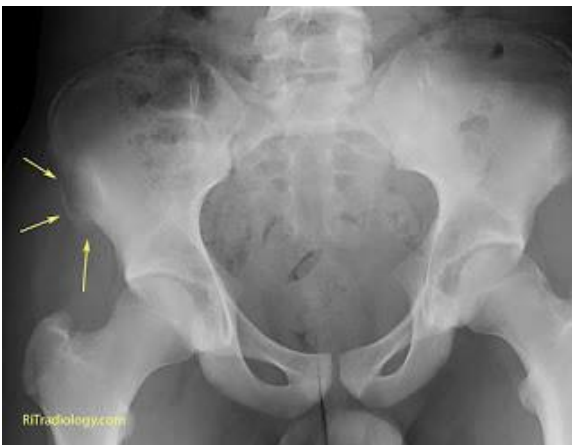

Avulsion fracture of the right anterior superior iliac spine in a 14 year old male

<http://radiologyinthaiblogspot.com/2012/07/avulsion-of-anterior-superior-iliac.html>